

# PRENATAL EXCLUSION OF CROUZON SYNDROME BY MUTATION ANALYSIS OF *FGFR2*

Vorapong Phupong<sup>1</sup>, Chalurmporn Srichomthong<sup>2</sup> and Vorasuk Shotelersuk<sup>2</sup>

<sup>1</sup>Department of Obstetrics and Gynecology, <sup>2</sup>Department of Pediatrics, Faculty of Medicine, Chulalongkorn University, Bangkok, Thailand

**Abstract.** Crouzon Syndrome is an autosomal dominant syndromic craniosynostosis characterized by premature closure of cranial sutures, exophthalmos, and midface hypoplasia. It is caused by multiple mutations in the *fibroblast growth factor receptor 2 (FGFR2)*. We describe prenatal genetic testing of *FGFR2* in a fetus of a mother whose previous child had Crouzon Syndrome due to an apparently *de novo* mutation, S351C. Sequence electropherograms of the exon 10 of *FGFR2* encompassing the codon 351 revealed only the normal sequence, thus predicting a very high likelihood of an unaffected fetus. The study was confirmed by the birth of a normal neonate. We report the use of molecular genetic testing to exclude Crouzon Syndrome due to *FGFR2* mutation prenatally. Prenatal diagnostic testing for a known mutation is a reasonable option for couples at risk for having a child with Crouzon Syndrome due to germline mosaicism. Molecular testing is more accurate and reliable than ultrasonography and provides families with reassurance.

## INTRODUCTION

Crouzon Syndrome (MIM 123500) is an autosomal dominant syndromic craniosynostosis characterized by premature closure of cranial sutures, exophthalmos, and midface hypoplasia. The birth prevalence of Crouzon Syndrome is estimated to be 15-16 per 1,000,000 births (Cohen and Kreiborg, 1992) with 30-60% of cases being sporadic (Al-Qattan and Phillips, 1997). The majority of patients with Crouzon Syndrome have mutations in the extracellular immunoglobulin III domain of the *fibroblast growth factor receptors 2 (FGFR2)* gene (Passos-Bueno *et al*, 1999). Here, we describe prenatal genetic testing for *FGFR2* S351C mutation in a fetus of a mother whose previous child had died of Crouzon Syndrome.

## MATERIALS AND METHODS

### Case evaluation

A 33-year-old woman's first child was diagnosed with Crouzon Syndrome. The patient's de-

tailed clinical and molecular features were previously described (case 4 in Shotelersuk *et al*, 2003). Briefly, the child had a severe form of Crouzon Syndrome with hydrocephalus, compressive optic neuropathy, and hearing loss; died of aspiration pneumonia at the age of 1 year (Fig 1). Mutation analysis of *FGFR2* revealed an S531C mutation (Fig 2A), which was not present in her parents. The parents were counseled that their risk of having another child with Crouzon Syndrome was low since the mutation appeared to be *de novo*.

After extensive counselling about the low risk of recurrent Crouzon Syndrome in her second pregnancy, the couple chose to undergo prenatal diagnostic testing for the *FGFR2* mutation. Amniocentesis was performed at 16 weeks gestation without complications. The amniotic fluid was sent for mutation analysis and chromosome studies; no abnormalities were detected. Serial ultrasound examinations at 7, 18, 28, and 37 weeks gestation revealed normal anatomy and growth of the fetus.

At 38 weeks gestation, the patient delivered a normal appearing female infant by repeat cesarean section.

### Mutation analysis

After informed consent was obtained, 10 ml

Correspondence: Dr Vorapong Phupong, Department of Obstetrics and Gynecology, Faculty of Medicine, Chulalongkorn University, Rama IV Road, Pathumwan, Bangkok 10330, Thailand.  
Tel: 66 (0) 2256 4241; Fax: 66 (0) 2254 9292  
E-mail: vorapong.p@chula.ac.th



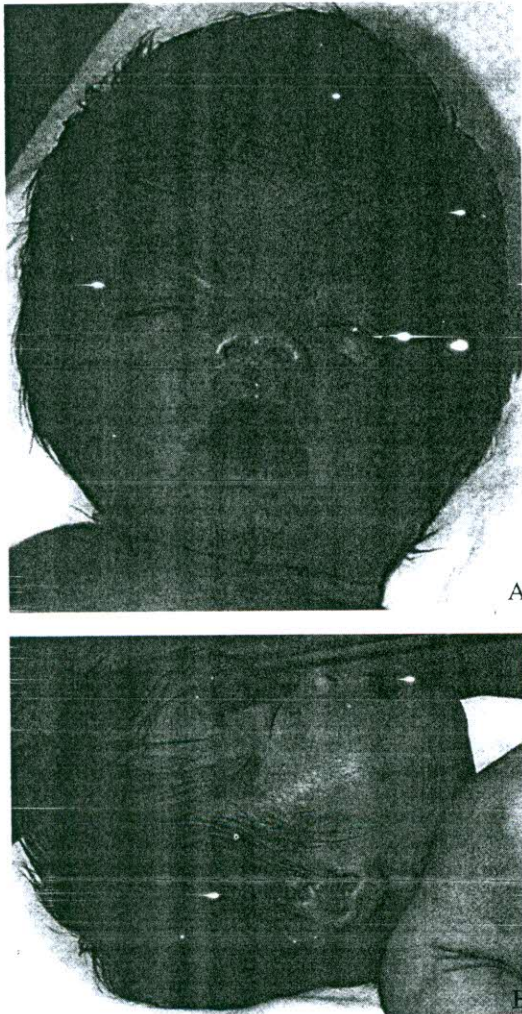

Fig 1—The affected child with Crouzon Syndrome had frontal bossing, proptosis, and maxillary hypoplasia.

of amniotic fluid was aspirated and used for DNA isolation by a QIAamp® DNA Mini Kit (QIAGEN, Valencia, CA, USA). The *FGFR2* exon 10 was amplified using previously described methods (Shotelersuk *et al*, 2002). The PCR product was then sent for direct sequencing at the National Science and Technology Development Agency, Bangkok, Thailand.

#### RESULT AND DISCUSSION

Sequence electropherograms revealed only a normal sequence (Fig 2B). Crouzon Syndrome

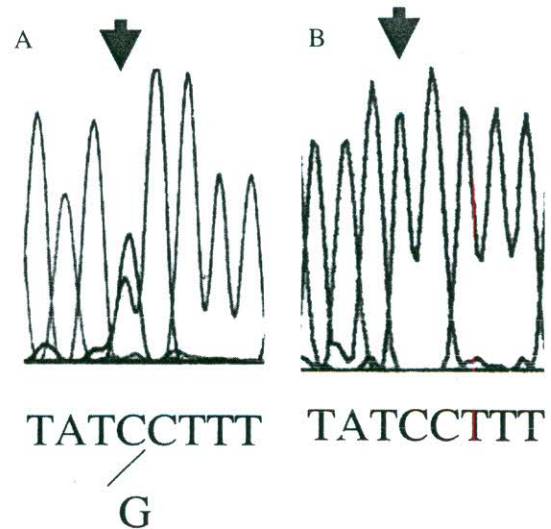

Fig 2—The sense sequence electropherograms in the affected previous child (A) and the unaffected fetus (B). The arrows show that the wild-type sequence, C, can be observed along with the mutant sequence, G, in the affected girl but only the wild-type sequence in the unaffected.

is an autosomal dominant condition but can occur sporadically as a result of a *de novo* mutation in *FGFR2*. The majority of Thai patients with Crouzon Syndrome are sporadic (Shotelersuk *et al*, 2003) and hence, the risk of having another child with the same syndrome is low for these parents. Nonetheless, because of gonadal mosaicism, the recurrence risk of an autosomal dominant condition in the siblings of a child with the disorder with unaffected parents does exist. The risk varies from condition to condition (Zlotogora, 1998). It appears to be approximately 6% for osteogenesis imperfecta type II (Byers *et al*, 1988) but only 0.02% for achondroplasia (Mettler and Fraser, 2000). The risk for Crouzon Syndrome has not been measured.

The first child had a clinically severe form of Crouzon Syndrome. She died at the age of 1 year, though many Crouzon patients live into adulthood. The severity was the main factor influencing the parents' decisions during the subsequent pregnancy. Despite a low recurrence risk, they decided to undergo prenatal diagnostic testing for the *FGFR2* mutation. The couple elected amniocentesis over chorionic villus sampling (CVS) due to the lower risk of fetal loss.

